Received: 02.10.2018 Accepted: 14.02.2019 Published: 25.02..2019 POLISH Journal of Radiology

**Original paper** 

# Evaluation of vertebral bone mineral density in scoliosis by using quantitative computed tomography

Orkun Sarioglu<sup>1A,B,D,E,F</sup>, Sinem Gezer<sup>1A,E</sup>, Fatme Ceren Sarioglu<sup>1D,E,F</sup>, Nevin Koremezli<sup>1B,D,F</sup>, Tolga Kara<sup>2B,D</sup>, Omer Akcali<sup>2A,D</sup>, Dinc Ozaksoy<sup>1A,F</sup>, Ali Balci<sup>1A,B,C,D</sup>

<sup>1</sup>Department of Radiology, Dokuz Eylul University Faculty of Medicine, Turkey <sup>2</sup>Department of Orthopaedics and Traumatology, Dokuz Eylul University Faculty of Medicine, Turkey

#### Abstract

**Purpose**: Scoliosis is described as a lateral curvature of the spine. We aimed to evaluate bone mineral density (BMD) in patients with scoliosis by using quantitative computed tomography (QCT) and compare the BMD of idiopathic and congenital scoliosis patients.

Material and methods: Forty-three patients aged 1 to 40 years with idiopathic, congenital, or neuromuscular scoliosis and 41 matched controls of the same sex and approximate age were included in the study. Measurements of BMD were performed by QCT analysis for each vertebral body from T12 to L5, and mean BMD was calculated for each case.

**Results**: Twenty-two of the patients with scoliosis were idiopathic, 15 were congenital, four were neuromuscular, and two were neurofibromatosis. The mean BMD values of patients with scoliosis were significantly lower compared with the control group (106.8  $\pm$  33.4 mg/cm<sup>3</sup> vs. 124.9  $\pm$  29.1 mg/cm<sup>3</sup>, *p* = 0.009). No significant difference in BMD values was found between idiopathic and congenital scoliosis patients (*p* > 0.05).

**Conclusions**: This study illustrated that the vertebral body BMD values of the patients with scoliosis were significantly lower than those seen in the control group.

Key words: scoliosis, quantitative CT, osteoporosis.

#### Introduction

Scoliosis is a complex three-dimensional problem that affects alignment of vertebral bodies. It is generally (80%) idiopa thic, but many congenital or developmental abnormalities may lead to anomalous sideways curvatures of the spine [1]. Congenital scoliosis is described as a lateral curvature of the vertebral column due to a developmental abnormality. Scoliosis that is not associated with any underlying anomaly is referred to as idiopathic scoliosis. Many studies have essayed to explain the aetiology and pathophysiology of scoliosis, which is thought to be multifactorial.

Low bone mineral density in adolescent idiopathic scoliosis was firstly revealed by Burner *et al.* [2] in 1982.

Until today, few studies have assessed the relationship between low bone mineral status and scoliosis in either paediatric or adult patients. The prevalence of osteoporosis and osteopaenia in patients with scoliosis was found to be greater than in the general population [3,4]. In most of these studies, bone mineral density (BMD) was measured by dual-energy X-ray absorptiometry (DEXA), which can result in failure in patients with scoliosis due to the projectional method of this technique.

In congenital scoliosis patients, the curve progression over time is greater and the ultimate prognosis is worse than in idiopathic scoliosis [1]. There are a few studies that assessed the relationship between BMD and scoliosis, but to our knowledge, there are no studies comparing

#### **Correspondence address:**

Dr. Orkun Sarioglu, Department of Radiology, Dokuz Eylul University Faculty of Medicine, Turkey, phone: +905320592732, e-mail: orkunsarioglu@gmail.com

#### Authors' contribution:

A Study design · B Data collection · C Statistical analysis · D Data interpretation · E Manuscript preparation · F Literature search · G Funds collection

BMD values of congenital and idiopathic scoliosis. We propose the hypothesis that BMD values in congenital scoliosis patients may be lower than idiopathic scoliosis patients associated with the presence at birth, accompanying developmental anomalies, and genetic syndromes.

Quantitative computed tomography (QCT) is a threedimensional non-projectional technique to quantify BMD. QCT provides detailed calculation of trabecular bone with elimination of cortex and extra-osseous calcifications. Therefore, it is suggested as an established technique for the evaluation of BMD [5]. There have been a number of studies that assessed the relationship between BMD and scoliosis by using DEXA. However, to our knowledge, evaluation of this relationship by using QCT has been reported in few studies. The aims of our study were to evaluate BMD in scoliosis patients by using QCT and to compare the BMD of idiopathic and congenital scoliosis patients. Also, the current study is the first to compare BMD values in patients with idiopathic and congenital scoliosis.

# **Material and methods**

The study was approved by the local Ethics Committee (Ethics Committee decision date and number: 07 May 2015, 12/01). Our hospital's imaging archive was scanned retrospectively during the period 2005-2016. Written informed consent was obtained from all patients.

## Patients

Forty-three patients aged one to 40 years with idiopathic, congenital, or neuromuscular scoliosis, on whom a computed tomography (CT) scan was performed were incorporated in the study. The diagnosis of scoliosis was made after a physical and radiographic examination by two spine surgeons and a senior radiologist. Patients with degenerative and traumatic scoliosis were excluded.

A gender- and age-matched control group was included in the study. Control cases were chosen randomly from the archives of our department. CT images of the patients and controls with any artefacts were excluded.

## Computed tomography imaging and assessment of BMD

Non-enhanced CT for 39 patients and 37 controls, and contrast-enhanced CT for four patients and four controls were performed using three different multi-detector CT (MDCT) scanners (Brilliance 64 Philips, Brilliance 16 Philips, and MX 8000 Philips; Philips Medical Systems<sup>®</sup>, Eindhoven, The Netherlands). CT scanning parameters were as follows: KV – 120 kVp; current – 120 mA; beam pitch – 0.688; and slice thickness – 0.75 mm. Routine multiplanar reconstructions were performed in standard sagittal and coronal planes, with a slice thickness of 1.0 mm and a reconstruction increment of 0.75 mm. Then, all images were transferred to a workstation (Philips Extended Brilliance Workspace V3.5.0.2254) to measure BMD by using the phantom-less QCT technique. The same senior radiologist performed all of the measurements.

The trabecular BMD (mg/cm<sup>3</sup>) of each vertebral body was measured from thoracic 12 to lumbar 5. Three measurements of the same vertebral body were noted, and the mean values were calculated. The thickness of the region of interest (ROI) was 1 cm. The ROI was placed at the middle of the vertebral body. The cortex, posterior venous plexus, and Schmorls' nodes were not included in the ROI. The mean ROI was nearly 2.5 cm<sup>2</sup>, and the total volume measured was about 2.5 cm<sup>3</sup>. We used our classic QCT BMD protocol by measuring CT number of fat and muscle area for calibration on the same slice, in accordance with the guidelines specified by the manufacturer (Figure 1). The present method has been reported as a useful and definitive procedure in the evaluation of BMD [6].

To eliminate the effect of contrast material on contrast-enhanced CT examinations, a formula:  $BMD = 0.91 \times mean BMD MDCT - 0.031$ , developed by linear regression analysis was used, as in some other studies [7,8].

## **Statistical analysis**

Continuous data are expressed as means  $\pm$  standard deviation (SD) and categorical variables as percentages. The distribution of continuous variables was evaluated by the Kolmogorov-Smirnov test and showed a normal distribution (p > 0.05). Because of this, BMD values between scoliosis patients and controls were compared with the independent t-test. The chi-square exact test was used for the comparison of categorical data while the independent t-test was used for the analysis of parametric variables. *P*-values of less than 0.05 were considered statistically significant. BMD changes in idiopathic and congenital scoliosis patients were assessed using univariate analysis test by considering the age. Statistical analysis was performed by using the Statistical Package for the Social Sciences (SPSS) version 22.0 (SPSS Inc., Chicago, IL, USA).

## Results

Twenty-three patients were female and 20 were male. Among the control group, 23 were female and 18 were male. The average age of the patient group was  $14.9 \pm 10.1$  years and in the control group it was  $15.1 \pm 10.2$  years. Twenty-two of the patients with scoliosis were idiopathic, 15 were congenital, four were neuromuscular, and two were neurofibromatosis. The average age in the idiopathic scoliosis patient group was  $16.5 \pm 6.2$  years and in the congenital scoliosis group it was  $9.7 \pm 7.1$  years. There was no significant difference regarding age (p = 0.94) and sex (p = 0.81) between scoliosis patients and controls. A significant difference was found in the mean ages between idiopathic and congenital scoliosis patients (p = 0.006).

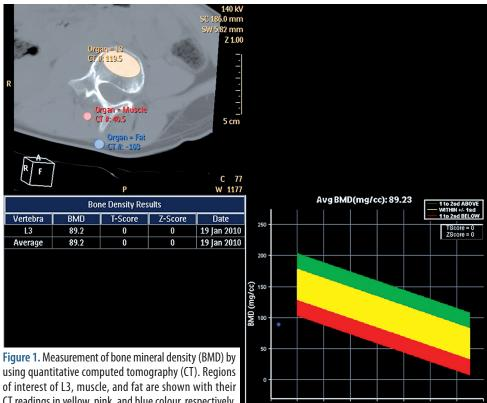

CT readings in yellow, pink, and blue colour, respectively. BMD was calculated as 89.2 mg/cm<sup>3</sup> in this example

The demographic data and QCT BMD values are outlined in Table 1. The mean BMD values of patients with scoliosis were significantly lower compared with the control group (106.8 ± 33.4 mg/cm<sup>3</sup> vs. 124.9 ± 29.1 mg/cm<sup>3</sup>, p = 0.009). A significant difference in BMD values between scoliosis patients and controls was found at all levels (L1 to L5, p = 0.002, 0.034, 0.007, 0.007, and 0.012, respectively) except the T12 level (p > 0.05).

In univariate analysis, no significant difference in BMD values was found between idiopathic and congenital scoliosis patients (p > 0.05).

#### Discussion

The mean BMD values of scoliosis patients measured by QCT were significantly lower compared with the control group in this study. Also, the relationship of BMD between idiopathic and congenital scoliosis patients was evaluated, and no significant difference was found. Although osteoporosis is the most common metabolic bone disease in adults, it is rare in childhood. The mechanism of osteoporosis in scoliotic patients is still unexplained. Low bone mass may be either a cause or a result in patients with scoliosis.

There are different imaging modalities to estimate BMD, including single-photon absorptiometry, dual-photon absorptiometry, DEXA, QCT, and qualitative ultrasound. DEXA is an accepted and frequently preferred areal measurement technique for monitoring BMD [9].

Table 1. Demographic features	and QCT	BMD values	of the patient and
control groups			

Factor	Patients ( <i>n</i> = 43)	Controls ( <i>n</i> = 41)	P-values
Age (year)*	$14.9 \pm 10.1$	$15.1 \pm 10.2$	
Female-to-male ratio	23/20	23/18	
BMD**			
Mean	106.8 ± 33.4	124.9 ± 29.1	0.009
T12	118.2 ± 45.7	128.6 ± 28.8	NS
L1	$106.0 \pm 34.0$	129.5 ± 32.6	0.002
L2	$107.2 \pm 32.3$	122.7 ± 33.6	0.034
L3	98.1±34.4	117.3 ± 28.8	0.007
L4	$102.0 \pm 36.2$	$122.1 \pm 30.0$	0.007
L5	$109.4\pm39.8$	129.6 ± 31.9	0.012

Values are expressed as: \*mean  $\pm$  standard deviation; \*\*mg/cm<sup>3</sup>(n).

 ${\sf QCT}-{\sf quantitative computerised tomography, BMD-bone mineral density, NS-not significant, L-lumbar, T-thoracic$ 

Although DEXA is quick, flexible, and has low radiation dose, it cannot separate cortical and trabecular bone. Moreover, DEXA may affect from aortic atherosclerosis, degeneration, and osteoarthrosis. Most of the studies in the literature were done using the DEXA method, which may lead to errors in scoliosis patients because of spinal deformities. The three-dimensional disorder of the vertebrae may provoke false results when DEXA is used for evaluating BMD in scoliosis. Especially in severe scoliosis, invalid results may occur due to positioning problems with DEXA [10]. It is also reported that both curvature and rotation of the spine may affect the DEXA results [11]. QCT is a unique volumetric technique that provides measurement of a particular area, and it supplies multiplanar reconstruction [12]. Furthermore, QCT allows differentiation of cortical and trabecular BMD. Additionally, quantification of BMD with QCT is independent of bone size, in contrast to DEXA. Therefore, we used QCT as a more recent and accurate technique to measure BMD in patients with scoliosis.

Various studies in the literature have described the relationship between osteoporosis and scoliosis [13-16]. The prevalence of osteoporosis in patients with adolescent idiopathic scoliosis is almost 20-38% [14,15,17,18]. These studies had limitations such as a low number of subjects and a lack of well-documented demographic data. Cheng et al. [13] investigated the association between BMD and adolescent idiopathic scoliosis in young women by using DEXA for areal and peripheral QCT for volumetric measurements. They reported that both areal and volumetric BMD in the control group was higher than in the AIS group. In our study, spinal QCT was preferred instead of peripheral QCT. Moreover, not only idiopathic scoliosis patients but also congenital and neuromuscular scoliosis patients were included in the current study. A study by Tahvildari et al. [19] reported low BMD in patients with adolescent idiopathic scoliosis by using DEXA. Sadat-Ali et al. [4] compared BMD values in patients with adolescent idiopathic scoliosis and their healthy siblings by using DEXA, and they found lower BMD values in the scoliosis group. Similarly to this study and the literature, we found statistically significant lower BMD values in patients with scoliosis compared with the control group.

It is known that patients with congenital scoliosis have a worse prognosis than idiopathic scoliosis. Thus, we were also interested in BMD values in these two patient groups. Nevertheless, we found no significant difference in BMD values between idiopathic and congenital scoliosis patients. This may be due to the small number of patients. Further studies with more subjects are needed to analyse BMD values in these two patient groups.

BMD may be affected from overload. There have been a few reports about microstructural abnormalities of the bone related to spinal deformity [16,18,20,21]. Shea *et al.* [20] reported that the convex side had lower bone mass than the concave side. They suggested that curvatures perform strength to facet joints and that concave and convex sides are subjected to compression and tension. Similarly to their results, Routh *et al.* [21] demonstrated that both bone mineral content and BMD were higher on the concave side. In addition, Schlager *et al.* [22] suggested that irregular loading may affect bone formation and provoke scoliosis.

It is unknown whether osteoporosis in scoliosis is a primary problem or secondary to the spinal abnormality. Cheng *et al.* [18] performed histomorphometric research to understand this issue. Anomalous metabolic and developmental activity in AIS were explained by the decreased osteoclasts in the trabecular compartment. These histological findings approve the theory that low bone mass may be the underlying problem. The osteopaenia might develop before the lateral curvature, and the low bone mass could be the main cause of spinal abnormality in these patients. Because bone mineral content is consistently associated with stamina and stability, osteopaenia may affect the spinal structure and provoke the spinal deformity.

It is a controversial question whether low BMD in patients with scoliosis is a temporary phenomenon or a permanent problem. Cheng *et al.* [15] conducted a prospective study by using DEXA and reported a persistent lowness in BMD. Fourteen girls with osteopaenic adolescent idiopathic scoliosis were followed up for three years, and DEXA results showed persistent low BMD. In another study [17], 196 patients with adolescent idiopathic scoliosis and 122 healthy controls were followed up for 3.5 years during periods of rapid growth. BMD was monitored by using DEXA and peripheral QCT. They reported that 86% of osteopaenic patients had persistent low BMD. In children, there is dynamic growth in the bone mass. If osteopaenia is a permanent problem, the patients may be vulnerable to osteoporosis in late adulthood.

The studies investigating the relationship between BMD and scoliosis features have conflicting results. A histomorphometric study by Cheng *et al.* [18] showed that there is no relationship between the degree of curvature in scoliosis and the BMD value. Contrary to this, a prospective study showed that osteopaenia might be an important risk factor in curve progression [23]. In addition, Lee *et al.* [24] reported a powerful inverse relationship between curve severity and BMD in patients with adolescent idiopathic scoliosis. They indicated that it might also be crucial to prevent osteopaenia as well as to control curve progression in patients with adolescent idiopathic scoliosis during the peripubertal period.

It is still unknown if it is necessary to treat osteoporosis or osteopaenia in scoliotic patients. This is due to the fact that the pathophysiology is still not fully explained. Understanding the effect of scoliosis on BMD will contribute to the treatment of both osteoporosis and scoliosis. Furthermore, the pathophysiology of both diseases will be more clearly understood. More prospective, randomised, and longitudinal follow-up studies should be performed to investigate whether low bone mass is an aetiological factor in scoliosis.

The study had some limitations. One of them was that it is a retrospective study. However, it is one of the few studies that used QCT for BMD assessment. Another limitation was the small sample size of patient and control groups. We plan to continue this study with a larger number of patients.

#### Conclusions

Using the QCT method can give more accurate results to determine BMD, especially in patients with scoliosis. This study demonstrated that the vertebral body BMD values of the patients with scoliosis were significantly lower than those of the control group. No significant difference in BMD values was found between idiopathic and congenital scoliosis patients. Osteoporosis is a known status in patients with scoliosis. However, the mechanism of this condition and its contribution to the treatment of scoliosis needs further investigation.

#### **Ethical statement**

All procedures performed in studies involving human participants were in accordance with the ethical standards of the institutional and/or national research committee and with the 1964 Helsinki Declaration and its later amendments or comparable ethical standards.

# **Conflict of interest**

The authors declare no conflicts of interest.

#### References

- Kim H, Kim HS, Moon ES, et al. Scoliosis Imaging: What Radiologists Should Know. Radiographics 2015; 35: 1316.
- Burner WL 3<sup>rd</sup>, Badger VM, Sherman FC. Osteoporosis and acquired back deformities. J Pediatr Orthop 1982; 2: 383-385.
- Li XF, Li H, Liu ZD, et al. Low bone mineral status in adolescent idiopathic scoliosis. Eur Spine J 2008; 17: 1431-1440.
- Sadat-Ali M, Al-Othman A, Bubshait D, et al. Does scoliosis causes low bone mass? A comparative study between siblings. Eur Spine J 2008; 17: 944-947.
- Guglielmi G, Lang TF. Quantitative computed tomography. Semin Musculoskelet Radiol 2002; 6: 219-227.
- Mueller DK, Kutscherenko A, Bartel H, et al. Phantom-less QCT BMD system as screening tool for osteoporosis without additional radiation. Eur J Radiol 2011; 79: 375-381.
- Bauer JS, Henning TD, Müeller D, et al. Volumetric quantitative CT of the spine and hip derived from contrast-enhanced MDCT: conversion factors. AJR Am J Roentgenol 2007; 188: 1294-1301.
- Baum T, Müller D, Dobritz M, et al. BMD measurements of the spine derived from sagittal reformations of contrast-enhanced MDCT without dedicated software. Eur J Radiol 2011; 80: 140-145
- 9. Lang TF. Quantitative computed tomography. Radiol Clin North Am 2010; 48: 589-600.
- Watts NB. Fundamentals and pitfalls of bone densitometry using dual-energy X-ray absorptiometry (DXA). Osteoporos Int 2004; 15: 847-854.
- Akseer N, Kish K, Rigby WA, et al. Does bracing affect bone health in women with adolescent idiopathic scoliosis? Scoliosis 2015; 10: 5.
- 12. Adams JE. Quantitative computed tomography. Eur J Radiol 2009; 71: 415-424.
- Cheng JC, Qin L, Cheung CS, et al. Generalized low areal and volumetric bone mineral density in adolescent idiopathic scoliosis. J Bone Miner Res 2000; 15: 1587–1595.

- 14. Cook SD, Harding AF, Morgan EL, et al. Trabecular bone mineral density in idiopathic scoliosis. J Pediatr Orthop 1987; 7: 168-174.
- Cheng JC, Guo X, Sher AH. Persistent osteopenia in adolescent idiopathic scoliosis: a longitudinal follow up study. Spine (Phila Pa 1976) 1999; 24: 1218-1222.
- Zhu F, Qiu Y, Yeung HY, et al. Trabecular bone micro-architecture and bone mineral density in adolescent idiopathic and congenital scoliosis. Orthop Surg 2009; 1: 78-83.
- Cheng JC, Hung VW, Lee WT, et al. Persistent osteopenia in adolescent idiopathic scoliosis--longitudinal monitoring of bone mineral density until skeletal maturity. Stud Health Technol Inform 2006; 123: 47-51.
- Cheng JC, Tang SP, Guo X, et al. Osteopenia in adolescent idiopathic scoliosis: a histomorphometric study. Spine 2001; 26: 19-23.
- Pourabbas Tahvildari B, Erfani MA, Nouraei H, et al. Evaluation of bone mineral status in adolescent idiopathic scoliosis. Clin Orthop Surg 2014; 6: 180-184.
- Shea KG, Ford T, Bloebaum RD, et al. A comparison of the microarchitectural bone adaptations of the concave and convex thoracic spinal facets in idiopathic scoliosis. J Bone Joint Surg Am 2004; 86: 1000-1006.
- 21. Routh RH, Rumancik S, Pathak RD, et al. The relationship between bone mineral density and biomechanics in patients with osteoporosis and scoliosis. Osteoporos Int 2005; 16: 1857-1863.
- Schlager B, Krump F, Boettinger J, et al. Characteristic morphological patterns within adolescent idiopathic scoliosis may be explained by mechanical loading. Eur Spine J 2018; 27: 2184-2191.
- Hung VW, Qin L, Cheung CS, et al. Osteopenia: a new prognostic factor of curve progression in adolescent idiopathic scoliosis. J Bone Joint Surg Am 2005; 87: 2709-2716.
- Lee WT, Cheung CS, Tse YK, et al. Association of osteopenia with curve severity in adolescent idiopathic scoliosis: a study of 919 girls. Osteoporos Int 2005; 16: 1924-1932.